

Hurler Syndrome: A report of three cases

Makhela J^{1*}, Kaushal K¹, Choraria S¹, Ranka M¹, Patel S B²

¹Resident, ²Professor

Department of Radiology, SBKS Medical Institute and Research Centre, Sumandeep Vidyapeeth, Vadodara, Gujarat, India

*Corresponding author email: dr.mohitg@yahoo.com

How to cite this article: Makhela J, Kaushal K, Choraria S, Ranka M, Patel S B. Hurler Syndrome: A report of three cases. IAIM, 2015; 2(6): 210-213.

Available online at www.iaimjournal.com

Received on: 19-03-2015

Accepted on: 15-05-2015

Abstract

The mucopolysaccharidoses (MPS) are a group of inherited metabolic disorders that result in widespread skeletal, visceral, and mental abnormalities. A defect in metabolic degradation leads to the storage of mucopolysaccharide macromolecules in the nervous system and other body tissues. The MPS are classified into various types, and there are additional diseases, such as the mucolipidoses and a gangliosidosis, that demonstrate similar clinical and radiologic findings. We hereby present 3 cases of Hurler Syndrome, Type I mucopolysaccharidoses, and enumerate there radiological characteristic radiological findings.

Key words

Mucopolysaccharidoses, Hurler Syndrome, Skeletal changes.

Introduction

Hurler syndrome is one of the mucopolysaccharidosis (MPS type IH). It carries an autosomal recessive inheritance and manifests in the first years of life. It is clinically characterized by mental retardation, corneal clouding, deafness and cardiac disease, with death resulting in first decade of life, often from cardiac disease. The diagnosis is made by combining the clinical findings with the characteristic radiological findings. We hereby present 3 cases of Hurler Syndrome.

Case series

Three siblings of age 12 year, 8 year and 7 year were referred to Department of Radiology, Dhiraj General Hospital with complains of intellectual and learning disability, short stature and growth retardation, thick, coarse facial features with low nasal bridge, Joint stiffness and loss of physical skills. Multiple X-rays were taken and showed macrocephaly, J-shaped sella, atlanto-axial subluxation, shortening and widening of long bones, pointing of proximal metacarpals, widening of anterior ribs (oar shaped/ paddle ribs), hypoplastic vertebra at thoracolumbar junction, anterior inferior



ISSN: 2394-0026 (P) ISSN: 2394-0034 (O)

vertebral body beaking, thoracolumbar kyphosis which are characteristic findings of Hurler Syndrome. **(Photo – 1 to 6)**

Photo – 1: Clinical photograph of patients.



Photo - 2: X-ray skull AP view: Macrocephaly.

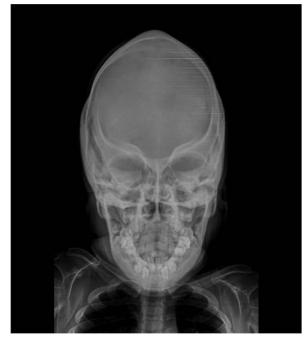

Discussion

Hurler's syndrome is a rare autosomal recessive disorder of mucopolysaccharide metabolism that leads to excessive lipoid accumulation in the central nervous system and other viscera. It occurs in approximately 1/100,000 births. The excessive mucopolysaccharides excreted in the urine are dermatan sulfate and heparin sulphate [1]. **<u>Photo – 3</u>:** X-ray skull Lateral view: J - Shaped sella and macrocephaly.

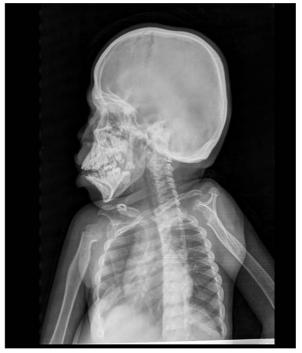

<u>Photo – 4</u>: X-ray both hand AP view: Proximal pointing of metacarpals, mildly angulated radius and ulna.

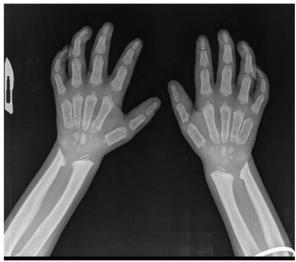

Patients are usually normal at birth and remain so until after the 1st year of life. Facial features then begin to coarsen, with the development of a large head, widely set eyes (hypertelorism), a sunken nose, large lips, and a protruding tongue. Teeth are short and malformed. Mental deterioration ensues and deafness gradually



develops. Hepatosplenomegaly, umbilical and inguinal hernias are common. As physical development ceases in the early years of life, affected individuals become dwarfed. A severe dorsolumbar kyphosis develops, along with multiple flexion contractures. The hands are trident and sometimes clawed. Death usually occurs in the 2nd decade, often following cardiac pneumonia or failure. Enzyme replacement therapy has been developed as a potential therapy for some patients with MPS-I [2, 5].

<u>**Photo – 5**</u>: X-ray foot AP view: Shortening and widening of bones, stubby phalanges.

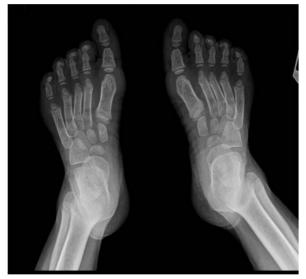

<u>**Photo – 6**</u>: X-ray D-L spine lateral view: L 2 small in size and posteriorly placed with inferior beaking.

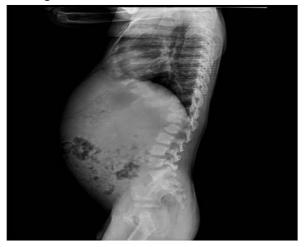

ISSN: 2394-0026 (P) ISSN: 2394-0034 (O)

Radiological changes seen in the skull include macrocephaly, frontal bossing, calvarial thickening, and premature closure of the sagittal and lambdoid sutures. Hydrocephalus is common. The sella turcica is enlarged and J shaped. Often, the facial bones are small and the mandibular angle is widened. Spinal changes are fairly typical. A thoracolumbar kyphosis develops secondary to vertebral body hypoplasia. The lower thoracic and upper lumbar bodies are small in their anterosuperior aspect and may be beaked inferiorly. The remaining vertebrae may be oval owing to convexity of the upper and lower surfaces [3]. The pedicles are often long and slender. Atlantoaxial subluxation has been reported as well as upper cervical instability. The ribs are overly wide, with tapered ends, producing a paddle or spatulated appearance. The ilia are flared, with obliquely directed acetabular roofs. Coxa valga or vara is common. Varus deformity of the humerus is characteristic. The tubular bones have widened diaphyses; this is more obvious in the upper extremities than in the lower. Often, the metacarpals and phalanges are short and wide, producing a trident hand. Osteoporosis is a frequent finding [4].

Conclusion

We concluded that Hurler syndrome is a rare inherited disorder of metabolism and is one of the lysosomal storage diseases referred to as mucopolysaccharidosis (MPS) that produce skeletal abnormalities, collectively termed "dysostosis multiplex". It produces characteristic clinical and radiological findings that are best diagnoses on conventional X-rays. Early diagnosis of the condition can help increase the patient's survival rate as specific enzyme replacement therapy has been developed as a potential treatment modality for some patients with MPS-I.

International Archives of Integrated Medicine, Vol. 2, Issue 6, June, 2015. Copy right © 2015, IAIM, All Rights Reserved.



References

- Muenzer J, Wraith JE, Clarke LA. Mucopolysaccharidosis I: Management and treatment guidelines. International Consensus Panel on Management and Treatment of Mucopolysaccharidosis I. Pediatrics, 2009; 123(1): 19-29.
- Bjoraker KJ, Delaney K, Peters C, Krivit W, Shapiro EG. Long term outcomes of adaptive functions for children with mucopolysaccharidosis I (Hurler syndrome) treated with hematopoietic stem cell transplantation. J Dev Behav Pediatr., 2006; 27: 290–6.
- 3. Banikazemi M. Mucopolysaccharidosis Type I. eMedicine pediatrics: Genetics

Source of support: Nil

and metabolic diseases. [updated on 2009 Apr 14]. Available from: http://emedicine.medscape.com/article/1599374.

- Schmidt H, Ullrich K, Lengerke HJ, Kleine M, Bramswig J. Radiological findings in patients with mucopolysaccharidosis I H/S (Hurler-Scheie syndrome) Pediatr Radiol., 1987; 17: 409–14.
- Hopkin RJ, Grabowski GA. Lysosomal storage diseases. In: Fauci A, Kasper D, Braunwald E, et al., editors. Harrison's Principles of Internal Medicine, 17th edition, New York NY: McGraw Hill; 2005, p. 2452–6.

Conflict of interest: None declared.