# **Case Report**

ISSN: 2394-0026 (P) ISSN: 2394-0034 (O)

# Diagnosis of fat necrosis on FNAC - A case report

# TH Kalidas Singh<sup>1</sup>, Gunvanti B. Rathod<sup>2\*</sup>

<sup>1</sup>P.G. Student, <sup>2</sup>Assistant Professor

Pathology Department, SBKS MI & RC, Sumandeep Vidyapeeth, Vadodara, Gujarat, India

**How to cite this article:** TH Kalidas Singh, Gunvanti B. Rathod. Diagnosis of fat necrosis on FNAC - A case report. IAIM, 2015; 2(6): 236-239.

# Available online at www.iaimjournal.com

**Received on:** 15-05-2015 **Accepted on:** 06-06-2015

#### **Abstract**

Fine needle aspiration (FNA) of the breast has gained significant credibility in the diagnosis of breast diseases especially malignancy. Fat necrosis of the breast is a phenomenon that occurs within breast adipose tissue following exposure to trauma. It can mimic breast cancer clinically or radiologically. FNA of fat necrosis is a useful tool in directing management and treatment of the patients and avoiding unnecessary surgeries although histopathological examination is the gold standard for the final diagnosis.

# **Key words**

Fine needle aspiration (FNA), Fat necrosis, Breast cancer.

#### Introduction

Fine needle aspiration (FNA) of the breast has gained significant credibility in the diagnosis of breast diseases especially malignancy [1]. It is a widely used technique for the initial diagnosis of mammary lesions. Fat necrosis is a benign non-suppurative inflammatory process of adipose tissue which was initially described in the breast in 1920 [2, 3]. Fat necrosis of the breast is a phenomenon that occurs within breast adipose tissue following exposure to trauma. Even with a clear history of previous trauma, the possibility of a malignancy should not be overlooked, as

patients' attention may only be drawn to the lump by an episode of trauma. We have presented here a case where we were able to find and document the typical features of fat necrosis.

# Case report

A 32 years old female patient was admitted with complains of gradually increasing painful mass in the right breast for the last 4 weeks. There was history of trauma. Local examination revealed firm tender lump in right breast measuring 4×3.5 cm. The nipple and overlying skin was normal

<sup>\*</sup>Corresponding author email: neempath@gmail.com

ISSN: 2394-0026 (P) ISSN: 2394-0034 (O)

with no axillary lymphadenopathy. Routine laboratory tests were within normal ranges.

FNAC of the lump was done at cytology clinic using a 22-guage needle attached to a 10 ml syringe [4-13]. The smears studied showed few scattered ductal epithelial cells, foamy histiocytes, lymphocytes, polymorphs, occasional histiocytic giant cell, few adipocytes on hemorrhagic background. (Microphotograph - 1, 2, 3) So the impression given was benign breast lesion suggestive of fat necrosis and close follow up was advised.

<u>Microphotograph – 1</u>: Hypocellularity with dirty background and fragments of adipose tissue (10X, H& E Stain).

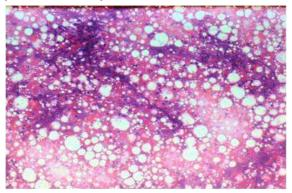

<u>Microphotograph – 2</u>: Foamy cells, polymorphs, lymphocytes and necrotic debris. (20X, H & E Stain).

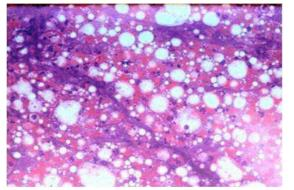

# **Discussion**

Fat necrosis of the breast is a benign condition that most frequently affects peri-menopausal women. It can mimic breast cancer clinically or radiologically. Hadfield described it as "an innocent lesion of the breast presenting itself most often in women between the fourth and fifth decades, frequently as a stonyhard tumor firmly fixed to the skin, often resembling an early cancer so closely that a wide resection of the breast has been performed" [14].

<u>Microphotograph – 3</u>: Giant cell in the necrotic debris (20X, H & E Stain).

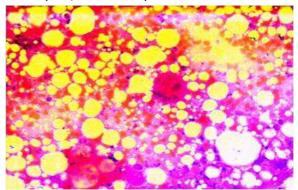

The main etiology of fat necrosis is trauma. As a result of the trauma, the adipocytes undergo necrosis and a benign inflammatory process results from the saponification of fat by blood and tissue lipase [15]. The incidence of the disease is estimated to be 0.6% in the breast, representing 2.75% of all benign lesions [2, 3, 14, 16]. Clinical presentation of fat necrosis can range from an incidental benign finding to a lump highly suggestive of cancer [17, 18]. It can present as single or multiple smooth, round, firm nodules or irregular masses which may be associated with ecchymosis, erythema, inflammation, pain, skin retraction or thickening, retraction lymphadenopathy nipple and simulating carcinoma [17, 19, 20, 21]. The mammographic appearance of fat necrosis include normal appearance (9%), discrete round or oval radiolucent oil cyst with thin capsule (27%), thickening and deformity of skin and subcutaneous tissue (16%), focal mass (13%), and ill-defined spiculated mass (4%) [22]. Sonographically solid masses of fat necrosis

ISSN: 2394-0026 (P) ISSN: 2394-0034 (O)

have well-circumscribed or ill-defined margins, and are often associated with distortion of the breast parenchyma [23]. It may appear as cystic or solid masses. Cystic lesions appear complex with mural nodules or with internal echogenic bands. Fat necrosis produces a wide spectrum of findings on MRI. Magnetic resonance images correlate well with the histology of fat necrosis. The abundant iron-containing siderophages cause a diffuse decrease in signal intensity on both T1- and T2- weighted images. A focal area of edema is seen as hyper intense zone on T2-weighted images.

On FNA, it is possible to sense a grainity texture through the penetrating needle. Greasy material will be collected and may bead up on air-dried slides. The typical cytological presentation includes histiocytes with foamy, vacuolated cytoplasm, multinucleated giant cells, blood pigment, and possibly foreign body granulomas. Neutrophils, lymphocytes and plasma cells can be seen in the background with acute inflammation predominating in the earlier stages. Chronic inflammation will predominate in the later stages and it, along with the formation of granulation tissue and fibrosis, can result in the creation of scar tissue which can mimic cancer. The few epithelial cells present may be considered atypical because of their prominent nucleoli, nuclear pleomorphism, hyperchromasia and mitotic figures [24].

The possible differential diagnosis will be malignant breast lesion, cryptococcosis of the breast and silicone granuloma. Certain ductal carcinomas have been known to coexist with fat necrosis but have a distinct population of malignant cells in conjunction with the typical histiocytes seen. The histiocytes seen in this lesion also contain vacuoles but they are not as large as those identified in the necrosis [25]. Core biopsy of breast lesions has been shown to be more sensitive than FNAC [26]. Parker, et al.

reported false negative rates of 1.2–1.5% with large core needle biopsy [27]. Hence surgical excision biopsy is indicated where there is still suspicion of malignancy.

#### **Conclusion**

In conclusion, there is a wide range of manifestations of fat necrosis clinically and radiologically. FNA of fat necrosis is a useful tool in directing management and treatment of the patients and avoiding unnecessary surgeries although histopathological examination is the gold standard for the final diagnosis.

# **References**

- Masood S. Inflammatory breast lesions in: Cytopathology of the breast: ASCP Theory and Practice of Cytopathology 5. USA ASCP Press Chicago; 1996, p. 51-76.
- 2. Adair FE, Munzer JT. Fat Necrosis of the female breast: Report of one hundred test cases. Am J Surg, 1947; 74: 117–28.
- 3. Pullyblank AM, Davies JD, Basten J, Rayter Z. Fat necrosis of the female breast Hadfield re-visited. Breast, 2001; 10(5): 388–91.
- Rathod GB, Ghadiya V, Shinde P, Tandan RK. Pleomorphic sarcoma in 60 years old male – A case report. International Journal of Current Microbiology and Applied Sciences, 2014; 3(8): 510-517.
- Gunvanti Rathod, Pragnesh Parmar, Sangita Rathod, Ashish Parikh.
  Suprascapular malignant fibrous histiocytoma – A case report. Discovery, 2014, 12(31): 50-53.
- Rathod GB, Goyal R, Bhimani RK, Goswami SS. Metaplastic carcinoma of breast in 65 years old female - A case report. Medical Science, 2014; 10(39): 77-81.

ISSN: 2394-0026 (P) ISSN: 2394-0034 (O)

- 7. Disha Singla, Gunvanti Rathod. Cytodiagnosis of renal cell carcinoma A case report. IAIM, 2015; 2(2): 133-137.
- 8. Gunvanti Rathod, Pragnesh Parmar. Fine needle aspiration cytology of swellings of head and neck region. Indian Journal of Medical Sciences, 2012; 66: 49-54.
- 9. Gunvanti Rathod, Sangita Rathod, Pragnesh Parmar, Ashish Parikh. Diagnostic efficacy of fine needle aspiration cytology in cervical lymphadenopathy – A one year study. International Journal of Medical and Pharmaceutical Sciences, 2014; 4(5):1-8.
- Mobeen Alwani, Gunvanti B. Rathod. Diagnosis of anaplastic thyroid carcinoma on fine needle aspiration cytology - A rare case report. IAIM, 2015; 2(3): 183-187.
- 11. Annie Jain, Gunvanti Rathod. Oncocytoma of parotid gland: A rare case report. IAIM, 2015; 2(4): 166-169.
- 12. Nupur Singla, Gunvanti Rathod, Disha Singla. Adenoid cystic carcinoma of the parotid gland A case report and review of literature. IAIM, 2015; 2(4): 182-186.
- 13. Anchal Bhola, Gunvanti Rathod, RK Tandan. Cystic metastatic squamous cell carcinoma A case report. IAIM, 2015; 2(5): 195-199.
- 14. Hadfield G. Fat necrosis of the breast. Br J Surg, 1930; 17: 673–82.
- 15. Agel NM, Howard S, Collier DS. Fat Necrosis of the Breast: A Cytological and Clinical Study. The Breast, 2001; 10: 342-45.
- 16. Lee BJ, Adair F. Traumatic fat necrosis of the female breast. Ann Surg, 1920; 72: 188–95.
- 17. Evers K, Troupin RH. Lipid cyst: Classic and atypical appearances. AJR Am J Roentgenol, 1991; 157(2): 271–3.

- 18. Soo MS, Kornguth PJ, Hertzberg BS. Fat necrosis in the breast: Sonographic features. Radiology, 1998; 206(1):261–9.
- 19. Hogge JP, Robinson RE, Magnant CM, Zuurbier RA. The mammographic spectrum of fat necrosis of the breast. Radiographics, 1995; 15(6): 1347–56.
- 20. Bassett LW, Gold RH, Cove HC. Mammographic spectrum of traumatic fat necrosis: The fallibility of "pathognomonic" signs of carcinoma. AJR Am J Roentgenol, 1978; 130(1): 119–22.
- 21. Orson LW, Cigtay OS. Fat necrosis of the breast: characteristic xeromammographic appearance. Radiology, 1983; 146(1): 35–8.
- 22. Pui MH, Movson IJ. Fatty tissue breast lesions. Clin Imag, 2003; 27(3): 150–5.
- 23. Haagensen CD. Traumatic fat necrosis in the breast, 2<sup>nd</sup> edition, Philadelphia: Saunders; 1971.
- 24. DeMay RM. Breast. In: The Art and Science of Cytopathology: Aspiration Cytology. Chicago, IL: American Society of Clinical Pathologists; 1996, p. 858.
- 25. Cibas ES, Ducatman BS. Breast. In: Cytology: Diagnostic Principles and Clinical Correlates. 3<sup>rd</sup> edition. Philadelphia, PA: Saunders Elsevier; 2009, p. 232-33.
- 26. Stefanik DF, Brereton HD, Lee TC, Chun BK, Citgay O, Dritschilo A. Fat necrosis following breast irradiation for carcinoma; clinical presentation and diagnosis. Breast, 1982; 8: 4–6.
- 27. Parker SH, Burbank F, Jackman RJ, Aucreman CJ, Cardenosa G, Cink TM, et al. Percutaneous large-core breast biopsy: A multi-institutional study. Radiology, 1994; 193(2): 359–64.

Source of support: Nil Conflict of interest: None declared.